Kidney Ultrasound Analysis Report

Patient Information:

Name: Ashini
ID: 31
Age: 35
Date: 2026-01-04

AI Detection Result Diagnosis: Severe CKD



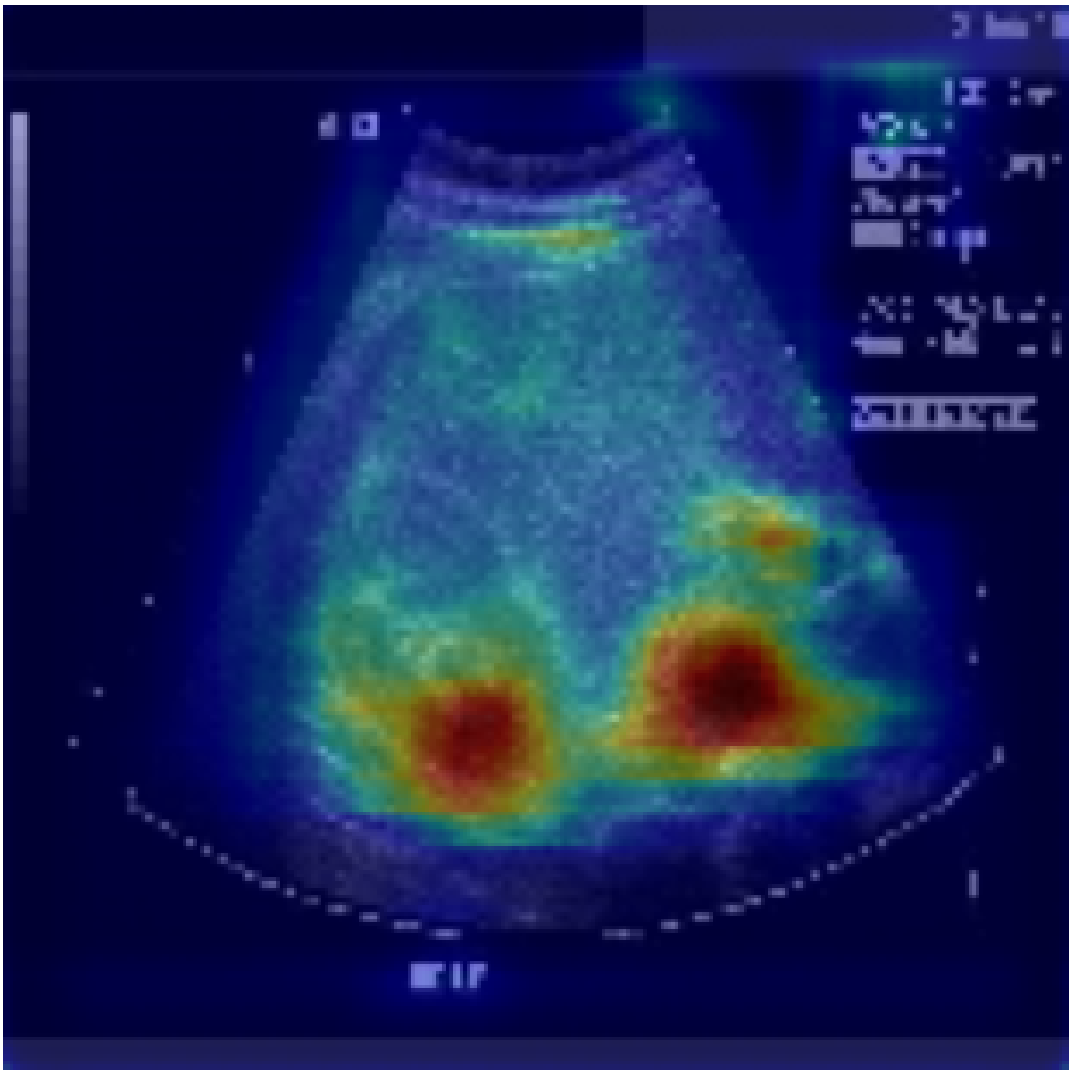

AI Diagnostic Findings:

- Condition Detected: Severe CKD

- Cortex Thickness (Max): 18.39 pixels
- Cortex Thickness (Avg): 6.52 pixels

Recommendation: Abnormal cortical thickness detected. Immediate referral to a Nephrologist is recommended for further eGFR and creatinine blood tests.

